# OPEN ACCESS ATLAS OF OTOLARYNGOLOGY, HEAD & NECK OPERATIVE SURGERY



#### TREATMENT OF EPISTAXIS IN CHILDREN

Epistaxis (bleeding from the nose) occurs commonly in children. They usually seek medical attention when it becomes a recurrent problem.

It can be classified by its anatomic location into anterior and posterior epistaxis; anterior epistaxis is far more common.

#### Aetiology

- Idiopathic
- Traumatic: nose picking
- Coagulopathy *e.g.* haemophilia and von Willebrand's disease
- Juvenile nasopharyngeal angiofibroma (See chapter: <u>Juvenile nasopharyngeal</u> <u>angiofibroma surgery</u>)

#### Anatomy

The nose has a rich vascular supply with substantial contributions from arteries originating from both the internal (ICA) and the external (ECA) carotid arteries.

The ECA system supplies blood to the nose via the facial and internal maxillary arteries. The superior labial artery is a terminal branch of the facial artery and contributes to the blood supply of the anterior nasal floor and anterior septum through its septal branch. The internal maxillary artery enters the pterygopalatine fossa where it divides into 6 branches: posterior superior alveolar, descending palatine, infraorbital, sphenopalatine, pterygoid canal, and pharyngeal (Figures 1 & 2). The descending palatine artery descends through the greater palatine canal and supplies the lateral nasal wall; a branch then returns to the nasal cavity via the incisive foramen to supply the anterior nasal septum. The sphenopalatine artery enters the nose near the posterior attachment of the middle turbinate to supply the

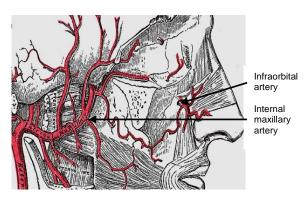

Simone Hadjisymeou, Nico Jonas

Figure 1: Internal maxillary artery entering pterygopalatine fossa through pterygomaxillary fissure (mandible removed)

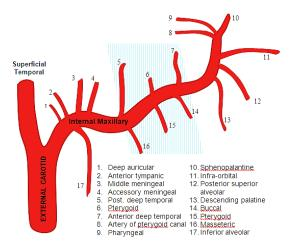

Figure 2: Branches of internal maxillary artery; blue shading denotes 2<sup>nd</sup> part of internal maxillary artery before it enters pterygopalatine fossa

lateral nasal wall; a branch also supplies the nasal septum.

The ICA contributes through the ophthalmic artery which enters the bony orbit via the superior orbital fissure and divides into several branches (*Figure 3*). The posterior ethmoid artery exits the orbit through the posterior ethmoid foramen, located 2-9mm anterior to the optic canal; the larger anterior ethmoid artery leaves the orbit through the anterior ethmoid foramen (*Figures 4*, *5*). The anterior and posterior ethmoidal arteries cross the ethmoid roof to enter the anterior cranial fossa and then descend into the nasal cavity through the cribriform plate where they divide into lateral and septal branches to supply the lateral nasal wall and nasal septum (*Figure 3*). Kiesselbach's plexus or Little's area is located on the anterior cartilaginous nasal septum; it is an anastomotic network of vessels originating from both the ICA and the ECA (*Figures 6, 7*).

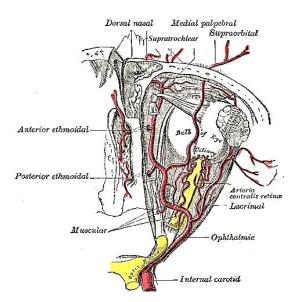

Figure 3: Ophthalmic artery gives rise to anterior and posterior ethmoidal arteries and the supratrochlear and supraorbital arteries

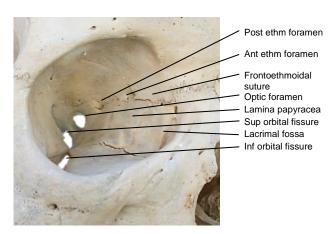

Figure 4: Right medial orbital wall illustrating the anterior and posterior ethmoidal foraminae

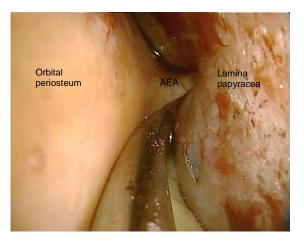

Figure 5: Anterior ethmoidal artery (AEA) exiting anterior ethmoidal foramen at level of frontoethmoidal suture line (right eye)

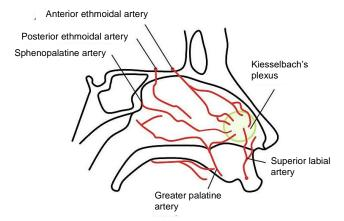

Figure 6: Arterial supply to nasal septum

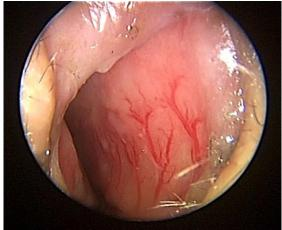

Figure 7: Prominent vessels located on the right anterior cartilaginous septum in Kiesselbach's plexus/Little's area

#### Assessment

Anterior rhinoscopy usually reveals a bleeding point, prominent anterior septal vessels or ulceration (*Figure 8*). If a likely source of bleeding is not apparent, then nasendoscopy should be performed to exclude a posterior cause for the epistaxis.

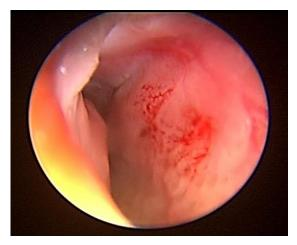

*Figure 8: Ulceration of the right anterior nasal septum causing epistaxis* 

#### First aid / Advice

While the nose is bleeding, sit the patient upright with the neck flexed and head forward. Pinch the anterior (soft) part of the nose between thumb and index finger for a few minutes to apply pressure to vessels in Little's area. Apply an ice pack to the forehead, to the bridge of the nose, or place a block of ice in the mouth to promote vasoconstriction and hence reduce blood flow to the nose 1, 2. These measures stop most acute nosebleeds.

#### **Cautery (chemical or electrocautery)**

Anterior epistaxis originating from prominent vessels on the anterior septum can usually be controlled by applying antiseptic cream to the nasal vestibule, or by cauterization. The basic equipment required for nasal cautery with silver nitrate and for monopolar or bipolar electrocautery is outlined in *Figures 9 & 10*.

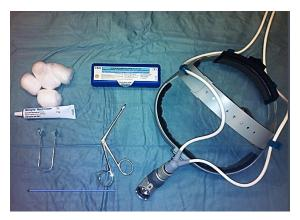

Figure 9: Headlight, local anaesthetic / decongestant preparation, Thudicum nasal speculum, dressing forceps, cotton wool, silver nitrate cautery stick and antibiotic ointment

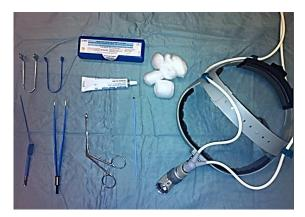

Figure 10: Headlight, local anaesthetic / decongestant preparation, insulated and non-insulated nasal specula, insulated bipolar forceps, insulated monopolar needle, dressing forceps, cotton wool and antibiotic ointment

#### Chemical cautery

A cotton wool ball is soaked in a decongestant and local anaesthetic and is placed in the anterior nasal cavity for 10 minutes. Cautery is done with a silver nitrate stick (*Figure 11*). When silver nitrate comes into contact with a wet surface it forms nitric acid which causes a chemical burn. Paraffin jelly is applied to the upper lip to prevent a chemical burn and staining from silver nitrate mixed with nasal mucus spills onto the upper lip (*Figure 12*).



Figure 11: Silver nitrate sticks

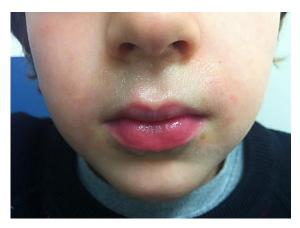

Figure 12: Paraffin jelly has been applied to the upper lip to avoid a chemical burn and staining of the skin by silver nitrate

The patient is asked to blow and clear the nose. Initially cauterize the area surroundding the bleeding point to shrink vessels that supply it; then cauterize the bleeding point (*Figure 13*). Apply silver nitrate for 5-10 seconds to each location to avoid a deep burn which may cause necrosis and a septal perforation. The parent / caregiver is instructed to apply antibiotic cream to the cauterized area for a week following cauterization.

#### Electrocautery (Figure 14)

Bipolar or monopolar cautery may be used when chemical cautery fails to control anterior epistaxis on at least two occasions. It is generally done under general anaesthesia in children.

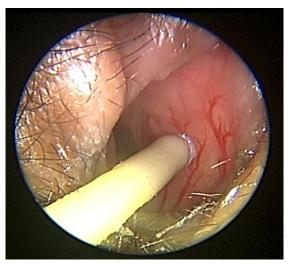

Figure 13: Cautery with silver nitrate to an anterior septal vessel

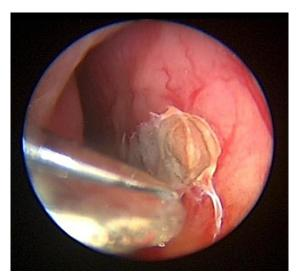

Figure 14: Cautery to anterior septal vessels using bipolar forceps

## **Complications of cautery**

These include nasal adhesions and septal perforation. Avoid cautery to opposing areas of the septum at the same sitting to reduce the chance of a septal perforation occurring. A chemical burn presenting as discoloration of the skin of the nasal vestibule and upper lip can persist for up to a week; hence the need to protect the skin by applying Vaseline to the upper lip.

#### **Surgical intervention**

This is considered if the former interventions fail to control anterior epistaxis, or with posterior epistaxis.

# Examination of the nose under general anaesthesia and electrocautery

- Prepare the nose with a topical decongestant and local anaesthetic
- Examine the nose with a 4mm Hopkin's rod or if not available, with a headlight and Killian's speculum
- Cauterize bleeding points with either an insulated monopolar needle or with bipolar forceps
- Occasionally cauterisation cannot be performed or is unsuccessful and nasal packing must be inserted to control bleeding

#### Sphenopalatine artery ligation

If electrocautery fails to control the bleeding, the next step to consider is endoscopic sphenopalatine artery ligation. An incision is made in the middle meatal wall just anterior to the posterior attachment of the middle turbinate. A mucosal flap is carefully elevated to identify the ethmoidal crest. The sphenopalatine artery is seen to enter the nasal cavity just posterior to the crest. The artery is clipped or cauterized using sphenopalatine bipolar forceps (*Figure 15*).

#### Other arterial ligations

Ethmoidal, internal maxillary or external carotid artery ligation is very rarely required in children (*Figure 15*). Internal maxillary and external carotid artery ligation have the added disadvantage that it precludes subsequent embolization should it be required.

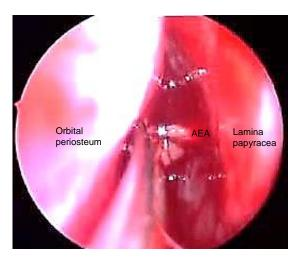

Figure 15: Liga clips being applied to the anterior ethmoidal artery (AEA)

#### **Embolisation**

Bleeding from the ECA system may be controlled with embolisation, either as a primary modality or when surgery has failed to control bleeding. Angiography is performed to check for the presence of unsafe communications between the ICA and ECA systems. Selective embolisation of the internal maxillary artery and sometimes the facial artery may be performed. The most common reason for failure is continued bleeding from the ethmoid arteries.

#### **Postoperative care**

Employ measures to promote healing of the cauterized areas e.g. saline nasal spray and antiseptic nasal ointment.

#### **Patient education**

The following measures are advised during the 1<sup>st</sup> few days following cauterization

- Saline nasal spray
- Antiseptic nasal ointment
- Avoid blowing the nose hard
- Avoid digital nasal manipulation/picking the nose
- Avoid aspirin and non-steroidal antiinflammatories (NSAIDs)

#### References

- Porter MJ. A comparison between the effect of ice packs on the forehead and ice cubes in the mouth on nasal submucosal temperature. *Rhinology*. 1991; 29(1):11-5
- Scheibe M, Wüstenberg EG, Hüttenbrink KB, Zahnert T, Hummel T. Studies on the effects of ice collars on nasal blood volume using optical rhinometry. *Am J Rhinol.* 2006; 20(4): 394-6

#### Authors

Simone Hadjisymeou MBBCh, BSc, MRCS (ENT) ENT Registrar Guys and St Thomas' Hospital London, United Kingdom <u>simonehadji@gmail.com</u>

#### **Author and Paediatric Section Editor**

Nico Jonas MBChB, FCORL, MMed Paediatric ENT Consultant Addenbrookes Hospital Cambridge University Hospital NHS Foundation Trust Cambridge, United Kingdom nicojonas@gmail.com

#### Editor

Johan Fagan MBChB, FCS(ORL), MMed Professor and Chairman Division of Otolaryngology University of Cape Town Cape Town, South Africa johannes.fagan@uct.ac.za

## THE OPEN ACCESS ATLAS OF OTOLARYNGOLOGY, HEAD & NECK OPERATIVE SURGERY www.entdev.uct.ac.za



The Open Access Atlas of Otolaryngology, Head & Neck Operative Surgery by Johan Fagan (Editor) johannes.fagan@uct.ac.za is licensed under a Creative Commons Attribution - Non-Commercial 3.0 Unported License

